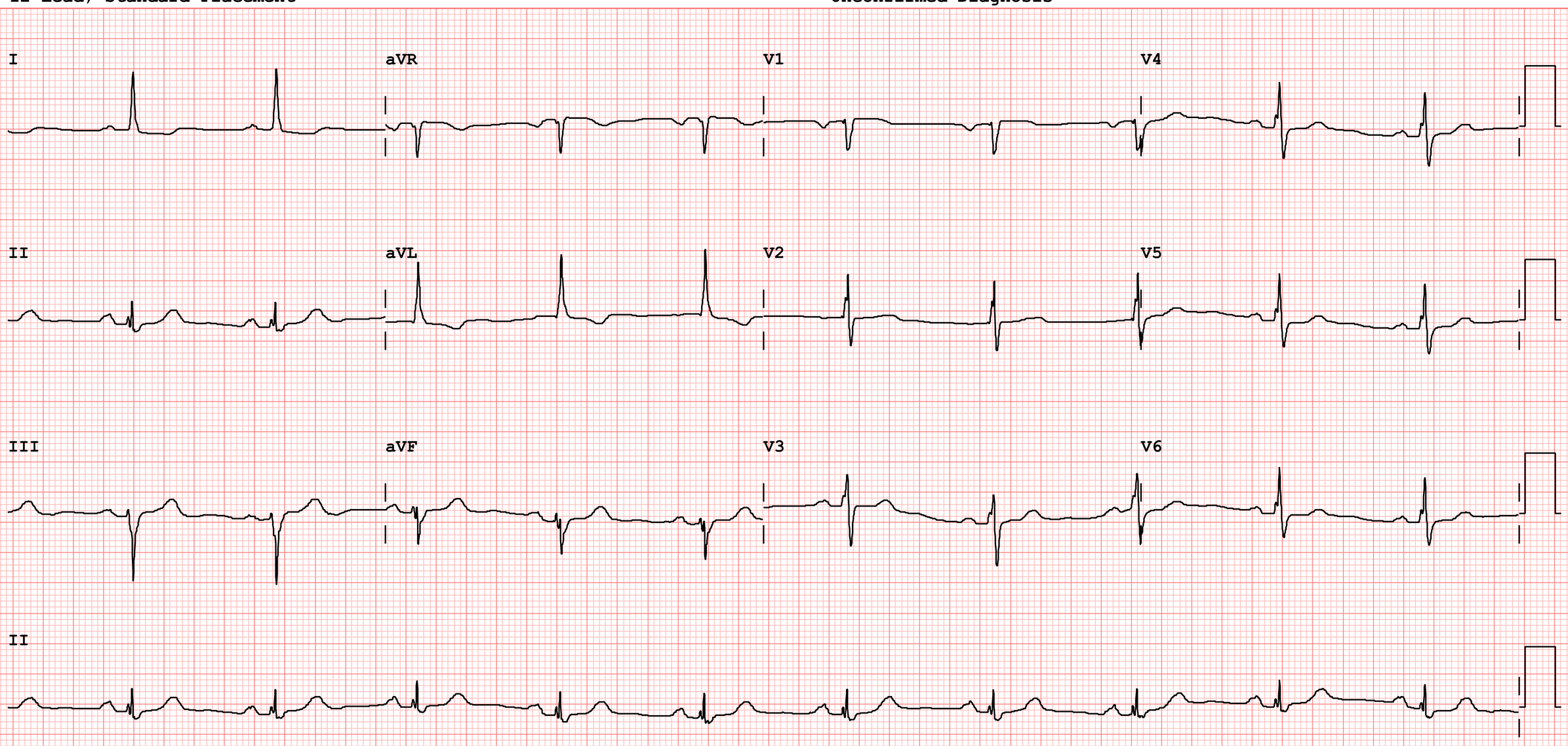
PANNATI MOGILI 24/07/2022 09:37:31

65 Years Male SRINIVASA HEART CENTRE,HNK,WGL.

Rate	63	. SINUS RHYTHM.....normal P axis, V-rate 50- 99
RR	952	. PROBABLE LEFT ATRIAL ENLARGEMENT.....P >50mS, <-0.10mV V1
PR	184	. BORDERLINE LEFT AXIS DEVIATION.....QRS axis (-15,-29)
QRSD	109	. ABNORMAL R-WAVE PROGRESSION, EARLY TRANSITION.....QRS area>0 in V2
QT	398	. BORDERLINE REPOLARIZATION ABNORMALITY.....ST dep & abnormal T
QTcB	408	. BORDERLINE ST ELEVATION, INFERIOR LEADS.....ST >0.06mV, II III aVF
QTcF	405	
--AXIS--		
P	58	
QRS	-25	
T	95	

- ABNORMAL ECG -

12 Lead; Standard Placement Unconfirmed Diagnosis



Device: Speed: 25 mm/sec Limb: 10 mm/mV Chest: 10.0 mm/mV F 60~ 0.15-150 Hz 100B CL P?